

METROPOLITAN RADIOLOGY & IMAGING CENTER

Department of Rhinology & Skull Base Surgery

Patient Name:	vishal	Date of Analysis:	2026-07-17 06:31
Patient ID:	PT-159395	Referring Doctor:	sivareddy venna
Age / Gender:	21 years / Male	Clinical Notes:	N/A

CT Scan Analysis & Measurement Overlays

Original CT Image



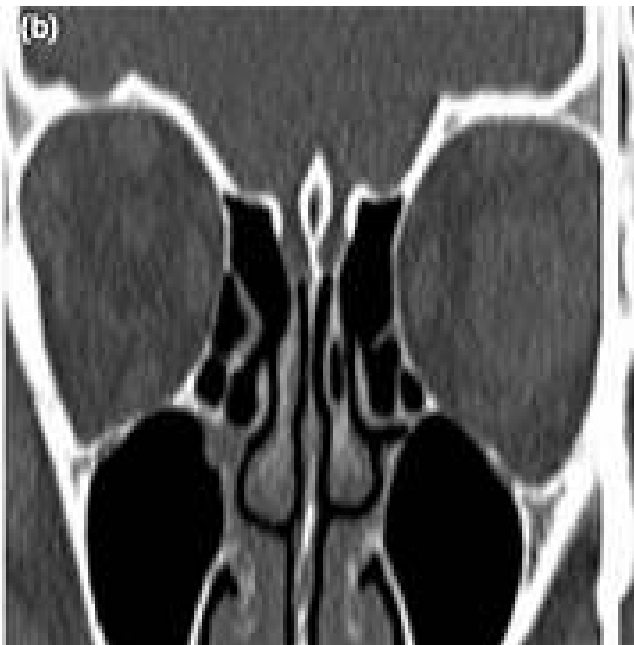

Annotated AI Measurements



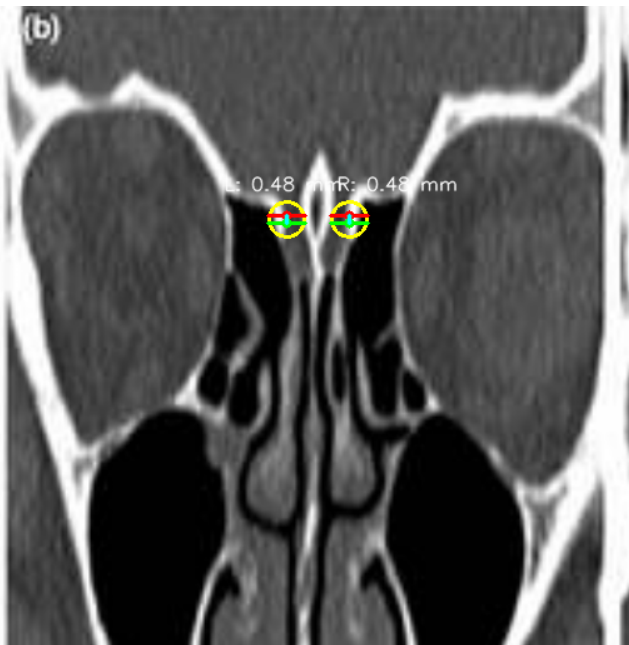

Quantitative Measurement & Risk Evaluation

Parameter	Value / Class	Clinical Range / Reference
Left Fossa Depth	0.48 mm	Keros I: 1-3mm II: 4-7mm III: 8-16mm
Right Fossa Depth	0.48 mm	Keros I: 1-3mm II: 4-7mm III: 8-16mm

Average Fossa Depth	0.48 mm	-
Keros Classification	Keros Type I	Confidence Level: 85.4%
Surgical Vulnerability	Low Risk	Based on lateral lamella vertical height

Diagnostic Impression & Risks:
Low Risk — Anatomically stable. Minimal risk of perforation.

Dr. sivareddy venna
Reporting Radiologist